

SOLUTIONS FOR **BASAL THUMB OSTEOARTHRITIS**

Patient's data:

Medical history:

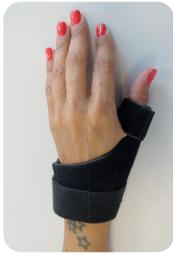

**JOINT REST SPLINTING
+ PROPRIOCEPTION EXERCISES
+ PHYSICAL THERAPY**
(paraffin baths or other methods...)

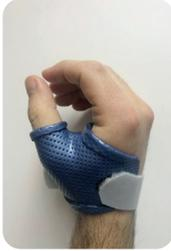

Possible biophysical stimulation

Report the radiological features of basal thumb osteoarthritis on the drawings.



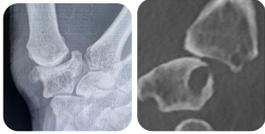

D. B. Herren, JHS(E) 2024



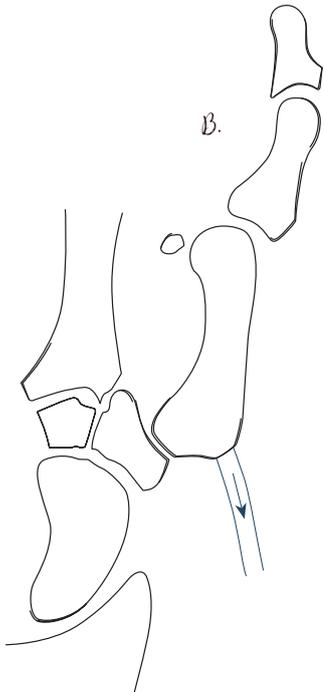

More frequent deformity in the sagittal plane to highlight associated problems

INTRA-ARTICULAR CORTICOSTEROID OR HYALURONIC ACID INJECTIONS



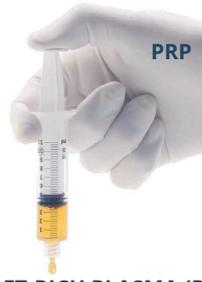

PLATELET-RICH PLASMA (PRP)



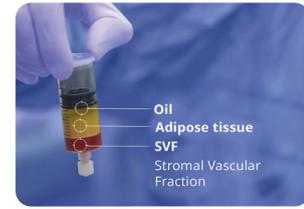

ADIPOSE TISSUE GRAFT

OSTEOTOMIES
(denervation or joint stabilization tech.)

CELL-FREE COLLAGEN MATRIX

OPEN OR ARTHROSCOPIC ARTHRODESIS
(K. wires, screws, staples)

ARTHROSCOPIC OR OPEN TM ARTHROPLASTY
(+/- interposition of Pyrocarbon or other materials)

TOTAL IMPLANT ARTHROPLASTY
(dual mobility or other types)

**TOTAL TRAPEZIECTOMY (OPEN OR ARTHROSCOPIC)
+/- SUSPENSION ARTHROPLASTY
+/- TENDON INTERPOSITION**
(all LRTI techniques)

ARTHROSCOPIC OR OPEN STT ARTHROPLASTY
(+/- interposition of Pyrocarbon or other materials)

STT OPEN OR ARTHROSCOPIC ARTHRODESIS
(K. wires, other tech)

.....
Patient's signature

.....
Doctor's signature